Malposition of Haemodialysis Central Venous Catheter: Case Report

Lawan M¹, Sulaiman MM¹, Shettima J², Yauba MS³, Loskurima U¹

ABSTRACT

Background: Central venous catheterization is a common procedure done to access a large vein for obtaining blood in haemodialysis, monitoring of central venous pressure and administration of fluids and drugs. Complications such as malposition of the CVC may occur following catheterization. **Case Summary:** We report a case of a 12-year-old male child managed for end stage kidney disease who had malposition of CVC into the left internal jugular vein after left subclavian vein insertion. **Conclusion:** Complications following CVC insertion are common. Real-time ultrasound guidance and post procedure chest radiograph are useful means for prevention and early detection of complications.

Key words: Malposition, central venous catheter, haemodialysis

¹Department of Internal Medicine, University of Maiduguri, PMB 1069 Maiduguri, Borno State, Nigeria. ²Department of Radiology, University of Maiduguri Teaching Hospital, PMB 1414 Maiduguri, Borno State, Nigeria.

³Department of Paediatrics, University of Maiduguri, PMB 1069, Borno State, Nigeria

Corresponding Author:

Dr. Mustapha Lawan, Renal Unit, Department of Internal Medicine, University of Maiduguri, Borno State, Nigeria. email: mustyngamdu@gmail.com Phone: +234 803 533 2192

Introduction

Central venous catheterization (CVC)is the process of inserting a catheter into a large vein in the internal jugular vein, subclavian or femoral vein¹peripherally inserted central catheter PICC. It is one of the basic procedures performed on patients for corrosive drugs and large volume fluid administration, total parenteral nutrition in intensive care units. Central venous catheters are also used in End stage renal disease patients for haemodialysis access². The procedure of CVC insertion is commonly associated with complication such as malposition, arrhythmia,

Access this article online

Quick Response Code

website:www.bornomedicaljournal.com

DOI: 10.31173/bomj.bomj_2107_18

infection, artery perforation, pneumothorax and haemotharax². Malposition of the CVC is a frequently encountered complication occurring in 3 to 15% of patients³. Although malposition can occur when either side are cannulated, it is more frequently seen when the procedure involves the left internal jugular or subclavian veins probably due to anatomic differences⁴.

We report the case of a 12-year-old child with malposition of the left subclavian vein haemodialysis catheter migrating into the internal jugular vein.

Case Summary

A 12-year-old child with End stage renal disease on maintenance haemodialysis, who had previous multiple subclavian cannulations. After routine monitoring, the neck and infra-clavicular region were cleaned with antiseptic solution, the site was infiltrated with local anaesthetic agent and via indirect (Seldinger) technique, left subclavian catheterization was done through the left subclavian vein. The procedural needle was inserted immediately inferior to the clavicle midpoint (1cm inferior to the junction of the medial and middle third of the clavicle) through the skin at approximately 45-degree angle, the plunger of the syringe was then pulled to suction/create negative pressure. Immediately blood entered the syringe further advancement of the needle was stopped and the needle stabilised with the nondominant hand while the syringe was removed to noticed blood coming out of hub of the needle that was neither pulsating nor bright red as that would be concerning for placement into an artery. Thumb of the



hand was placed over the hub of the needle to prevent blood loss and air entering the needle to cause air embolism. The guide wire was inserted and advanced, the needle/trocar was then removed leaving the guide wire in place. Distal aspect of the catheter was placed over the tip of the guide wire and advanced until the guide wire came out of the catheter. The catheter was advance into the vessel and fixed at 8 cm through the guide wire. As the catheter was noticed to be in the vein, the guide wire was pulled out gently. Placement of the catheter was checked using syringe to verify blood return and the flushed with normal saline. About fifteen minutes into the commencement of dialysis the catheter was noticed to be malfunctioning and swelling was noticed around the neck. The session was suspended and a control postero-anterior chest radiograph of the patient was obtained. This radiograph revealed that the tip of the catheter was fixed in the left internal jugular vein (Figure 1). The catheter was removed and pressure applied at site. Patients' vital signs checked and were normal.

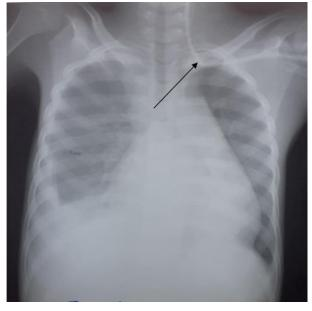

Figure 1: Chest Radiograph showing double lumen central venous catheter inserted by left subclavian vein with the tip reaching the ipsilateral Internal jugular vein (Arrow).

Discussion

Central venous catheter insertion is a common procedure used in drugs administration, monitoring central venous pressure (CVP) and as an access for haemodialysis. Central venous catheters also known as central lines can be centrally or peripherally inserted; however, the commonly preferred technique

is the centrally inserted internal jugular or subclavian veins⁵. The incidence rate for catheter-related or procedure-related complications has been found to be 1-42%. These complications include arterial puncture, pneumothorax, injury to veins and nerves, infection, thrombosis, malposition, folding of the catheter, haemothorax, cardiac tamponade, air embolism, arrhythmia, and death⁷.

Indications for CVCs in paediatric patients can either be for surgical or medical reasons. Although it's use in children are similar to the adult patients, attaining central venous access in children is more difficult because of the smaller vessel dimensions and sharper more angulated routes to the subclavian and internal jugular veins. Janik et al reported a rate of 7.3% for this complication in children under the age of five⁷. The most common reason for early dysfunction of the catheter is the improper location of the catheter tip, which can be determined through radiography. Malposition of CVC is more common in subclavian approach. Some studies have reported a slightly higher risk of malposition in the approach through the right subclavian vein compared to the left subclavian vein, although others found no such difference8. More commonly, malposition happens in the ipsilateral internal jugular vein. An Incidence of up to 60% is noted in some case series⁵. However, the catheter tip is rarely inserted into brachiocephalic, azygous, superior intercostal veins, or the internal and subclavian veins of the opposite side.

Prevention of malposition of CVC can be achieved by using real-time ultrasound to guide insertion of catheters and can detect the catheter with the guide wire in situ within the superior vena cava. This helps to detect complications such as malposition before removal of guidewire. Availability of such equipment is restricted especially in poor resource setting such as ours.

Conclusion

CVCs remain the sole access in majority of patients and an important means to obtain venous access (VA) as a bridge to the placement and maturation of an arteriovenous fistula (AVF) or arterio-venous graft (AVG)¹.CVC insertion is still a blind process, use of ultrasound-guided insertion has advantage in terms of improved accuracy of insertion site. Assessing the location of the tip of the catheter is still a challenge during insertion9. Transoesophageal echocardiography can detect the location of the tip of

Malposition of Central Venous Catheter

the catheter in relation to the Superior Vena Cava (SVC) and Right Atrium (RA), but its availability as a bedside tool is very limited. Chest radiograph should be performed after the procedure to confirm appropriate placement of the catheter tip and early of complications.

References

- Adamu SA, Ahmed M, Usman MT, Yusuf ST. An Audit of the central venous catheterization in the University of Maiduguri Teaching Hospital, Maiduguri, Borno state, Nigeria.IOSR Journal of Dental and Medical Sciences (IOSR-JDMS) e-ISSN: 2279-0853, p-ISSN: 2279-0861.Volume 13, Issue 3 Ver. III. (Mar. 2014), PP 04-07
- **2.** McGee DC, Gould MK. Preventing complications of central venouscatheterization. N Engl J Med. 2003;348(12):1123–33.
- **3.** Ali AM, Ahmad A, Marjan J, A Rare Central Venous Catheter Malposition: A Case Report. Anesth Pain Med. 2014 February; 4(1): e16049.
- **4.** Lim JA, Jee Ch, Kwak KH. The malpositionng of central venous catheter through a sheath

- introducer via the left internal jugular vein. A case report. Medicine 2017; 96: 24e7187.
- Demet C, Ahmet M, Sema O, Gizem I. Malposition of subclavian vein catheter inserted through indirecttechnique in a pediatric liver transplantation: a case report. Cases Journal 2009, 2:7998
- 6. De Jonge RC, Polderman KH, Gemke RJ: Central venous catheteruses in the pediatric patient: Mechanical and infectious complications. PediatrCrit Care Med 2005, 6:329-339.
- 7. Polderman KH, Girbes AR: Central venous catheter use Part 1: mechanical complications. Intensive Care Med 2002, 28:1-17.
- 8. Kujur R, Manimala Rao S, Mrinal M (2009) How correct is the correctlength for central venous catheter insertion? Indian J Critical Care Med13(3): 159-162
- Vaishali W, Sheetal S, Rajeev, Malpositioning of Central Venous Catheter: A Case Report. J Anest&Inten Care Med 7(1): JAICM.MS.ID.555703 (2018)

Cite this Article as: Lawan M, Sulaiman MM, Shettima J, Yauba MS, Loskurima U. Malposition of Central Venous Catheter: Case Report. Bo Med J 2021;18(1):1-3 Source of Support: Nil, Conflict of Interest: None declared

